



# International Journal of Dermatology, Venereology and Leprosy Sciences

E-ISSN: 2664-942X  
P-ISSN: 2664-9411  
[www.dermatologypaper.com](http://www.dermatologypaper.com)  
Derma 2019; 2(2): 28-31  
Received: 05-05-2019  
Accepted: 15-05-2019

**Roohi Sharma**  
Assistant Professor,  
Department of Pharmacology  
and Therapeutics, ASCOMS  
Sidhra, Jammu and Kashmir,  
India

**Reeta Gupta**  
Professor, Department of  
Dermatology, Venereology and  
Leprosy, ASCOMS Sidhra,  
Jammu and Kashmir, India

**Pavan Malhotra**  
Professor & Head, Department  
of Pharmacology and  
Therapeutics, ASCOMS  
Sidhra, Jammu and Kashmir,  
India

**Corresponding Author:**  
**Reeta Gupta**  
Professor, Department of  
Dermatology, Venereology and  
Leprosy, ASCOMS Sidhra,  
Jammu and Kashmir, India

## Comparison of cyclosporine and betamethasone minipulse therapy in management of Alopecia areata

**Roohi Sharma, Reeta Gupta and Pavan Malhotra**

**DOI:** <https://doi.org/10.33545/26649411.2019.v2.i2a.60>

### Abstract

**Background:** Alopecia Areata (AA) is an autoimmune condition that attacks the hair follicles, causing non scarring hair loss. The present study compared cyclosporine and betamethasone minipulse therapy as treatments for AA.

**Materials & Methods:** 56 cases of Alopecia Areata were divided into 2 groups of 28 each. Group I patients were prescribed oral cyclosporine and group II were given betamethasone minipulse therapy. Patients' self-assessments were graded on a 4-point scale as excellent, good, fair, or poor.

**Results:** Alopecia areata was seen in 12 in group I and 8 in group II, Alopecia totalis 10 in group I and 12 in group II and Alopecia universalis 6 in group I and 8 in group II. Nail changes were seen in 12 in group I and 7 in group II, family history was present in 5 in group I and 6 in group II and extent of hair loss was mild in 15 and 12 in group I and II respectively, severe in 13 and 16 in group I and II respectively. 8 cases in group I and 4 in group II had excellent response, 12 in group I and 6 in group II had good, 5 in group I and 12 in group III had fair and 3 in group I and 6 in group II had poor response.

**Conclusion:** Oral cyclosporine found to be better than betamethasone minipulse therapy in treatment of cases of AA.

**Keywords:** Alopecia areata, betamethasone minipulse, cyclosporine

### Introduction

Alopecia Areata (AA) is an autoimmune condition that attacks the hair follicles, causing non scarring hair loss. A systemic review of the epidemiology of AA indicated a similar worldwide lifetime incidence of around 2%. Some smaller studies indicate a slight female-to-male gender bias, but this may be due to higher female concern regarding hair loss and subsequent treatment [1].

AA typically presents as smooth, sharply demarcated, round patches of hair loss without atrophy with "exclamation point hairs" observed on the periphery of the patches [2]. Special designations of the disease include alopecia universalis (AU) (total body hair loss), alopecia totalis (AT) (total scalp hair loss) or alopecia in an ophiasis pattern (band-like hair loss on the temporal and occipital scalp. Less common variants include the diffuse variant with widespread thinning of hair across the scalp or the reticular pattern with recurrent hair loss in one area and spontaneous hair regrowth in another. Ophiasis inversus causes band-like hair loss in the frontoparietotemporal area [3].

Several forms of systemic corticosteroids have been tried for the treatment of AA; however, their efficacy and recommended regimens and doses are controversial [4]. Cyclosporine can reduce peri-follicular lymphocytic infiltrates and also appears to be effective for the treatment of AA. Betamethasone minipulse therapy has been reported to show equally good results and fewer side effects than daily therapy, it is regarded as a relatively safe and effective therapeutic option for the treatment of AA [5]. The present study compared cyclosporine and betamethasone minipulse therapy as treatments for AA.

### Materials & Methods

The present study comprised of 56 cases of Alopecia Areata of both genders. All were informed regarding the study and their consent was obtained.

Demographic profile of patients such as name, age, gender, occupation etc. was recorded. A thorough clinical examination was performed. Complete blood count, serum electrolytes, glucose, lipid profile, uric acid and creatinine were closely observed.

Type, family history and nail changes was recorded. Patients were divided into 2 groups of 28 each. Group I patients were prescribed oral cyclosporine and group II were given betamethasone minipulse therapy.

Patients' self-assessments were graded on a 4-point scale as excellent, good, fair, or poor. Results thus obtained were subjected to statistical analysis. P value less than 0.05 was considered significant.

**Results**

**Table 1:** Distribution of patients

Total- 56		
Groups	Group I	Group II
Drug	Cyclosporine	Betamethasone minipulse therapy.
M:F	15:13	14:14

Table I shows that there were 15 males and 13 females in group I and 14 males and 14 females in group II.

**Table 2:** Assessment of parameters

Variables	Parameters	Group I	Group II	P value
Type	Alopecia areata	12	8	0.02
	Alopecia totalis	10	12	
	Alopecia universalis	6	8	
Nail Changes	Yes	12	7	0.01
	No	16	21	
Family history	Yes	5	6	0.05
	No	23	22	
Extent of scalp hair loss	Mild	15	12	0.12
	Severe	13	16	

Table II, graph I shows that alopecia areata was seen in 12 in group I and 8 in group II, Alopecia totalis 10 in group I and 12 in group II and Alopecia universalis 6 in group I and 8 in group II. Nail changes were seen in 12 in group I and 7 in group II, family history was present in 5 in group I and 6 in group II and extent of hair loss was mild in 15 and 12 in group I and II respectively, severe in 13 and 16 in group I and II respectively. The difference was non- significant (P> 0.05).



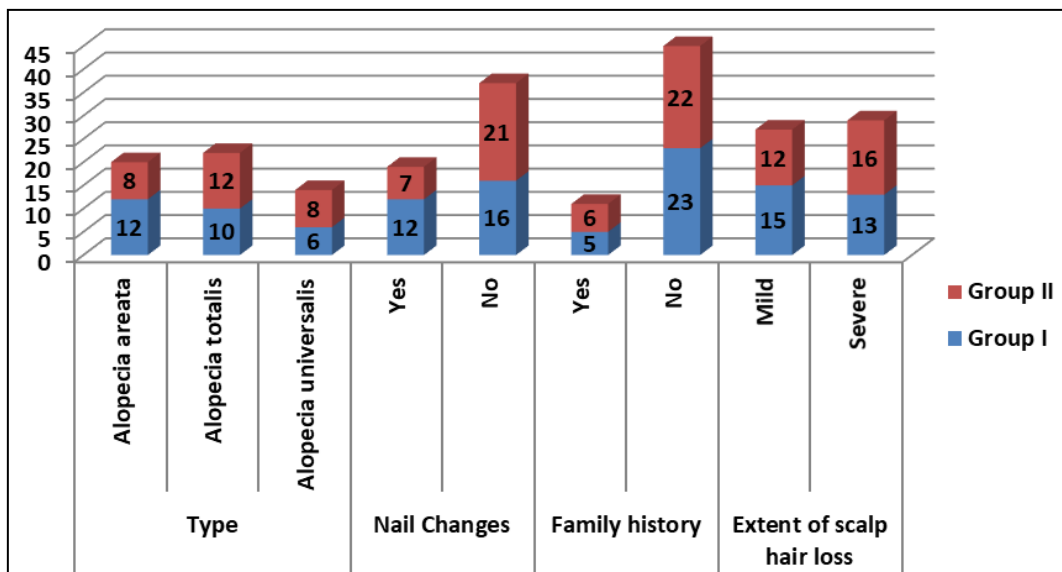

**Graph 1:** Assessment of parameters

**Table 3:** Assessment of treatment response

Groups	Response	Excellent	Good	Fair	Poor
Group I	Mild	3	8	2	2
	Severe	5	4	3	1
	Total	8	12	5	3
Group II	Mild	1	3	5	2
	Severe	3	3	7	4
	Total	4	6	12	6

Table III, graph II shows that 8 cases in group I and 4 in group II had excellent response, 12 in group I and 6 in group

II had good, 5 in group I and 12 in group III had fair and 3 in group I and 6 in group II had poor response.



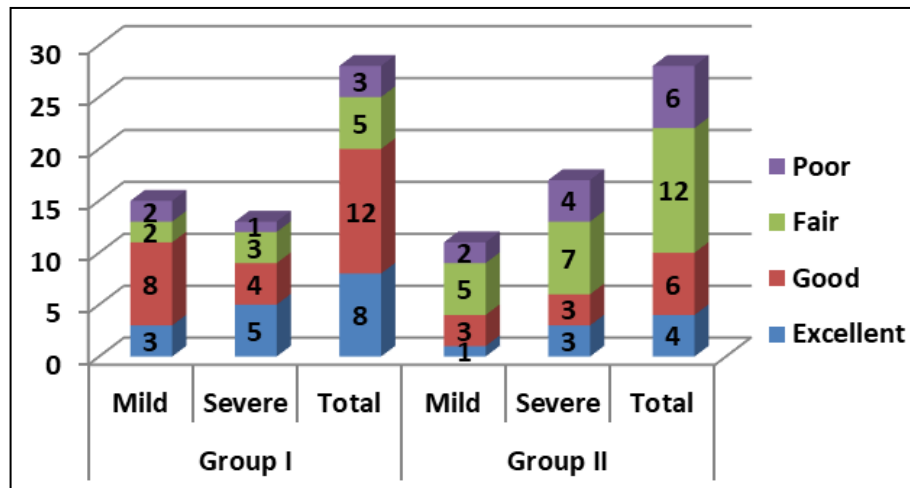

Graph 2: Assessment of treatment response

### Discussion

Alopecia areata (AA) is a complex autoimmune condition that causes nonscarring hair loss. It typically presents with sharply demarcated round patches of hair loss and may present at any age. In this article, we review the epidemiology, clinical features, pathogenesis, and new treatment options of AA, with a focus on the immunologic mechanism underlying the treatment [6]. Nail abnormalities are associated with the disease with an incidence estimated between 7% and 66%. Most frequently, nail pitting is observed, although AA is also associated with trachyonychia, Beau's lines, onychorrhexis, nail thinning or thickening, onychomadesis, punctate or transverse leukonychia, red spot lunulae, and koilonychia [7]. Other commonly associated conditions are thyroid disease (8%–28%), vitiligo (1.8–16%) and atopy (1%–52%). Other skin conditions that may be confused with AA include traction alopecia, temporal triangular alopecia, androgenic alopecia, trichotillomania, tinea capitis, secondary syphilis, pressure-related alopecia, aplasia cutis, chemotherapy-induced alopecia, telogen effluvium, and the many forms of cicatricial alopecia [8].

A variety of treatment modalities for alopecia areata (AA) are available, including topical, intralesional, and systemic steroids; topical immunotherapy; anthralin; minoxidil; photochemotherapy; and systemic agents such as cyclosporine, methotrexate, sulfasalazine, and biologics. However, no definitive therapy, and particularly no definite systemic treatment, currently exists for AA [9]. The present study compared cyclosporine and betamethasone minipulse therapy as treatments for AA.

In present study, there were 15 males and 13 females in group I and 14 males and 14 females in group II. Jang *et al.* [10] assessed and compared cyclosporine and betamethasone minipulse therapy as treatments for AA in 88 patients who received at least 3 months of oral cyclosporine (n=51) or betamethasone minipulse therapy (n=37) for AA. Patients with  $\geq 50\%$  of terminal hair regrowth in the alopecic area were considered responders. The responder of the cyclosporine group was 54.9% and that of the betamethasone minipulse group was 37.8%. In the cyclosporine group, patients with mild AA were found to respond better to the treatment. Based on the patient self-assessments, 70.6% of patients in the cyclosporine group and 43.2% of patients in the betamethasone minipulse group rated their hair regrowth as excellent or good. Side effects

were less frequent in the cyclosporine group.

We found that Alopecia areata was seen in 12 in group I and 8 in group II, Alopecia totalis 10 in group I and 12 in group II and Alopecia universalis 6 in group I and 8 in group II. Nail changes were seen in 12 in group I and 7 in group II, family history was present in 5 in group I and 6 in group II and extent of hair loss was mild in 15 and 12 in group I and II respectively, severe in 13 and 16 in group I and II respectively. Cyclosporine is an immunosuppressive agent that inhibits helper T-cell activation and suppresses interferon gamma production. For these reasons, cyclosporine has been used alone or in conjunction with corticosteroids to treat AA. Even though it has various adverse effects (especially nephrotoxicity, immune suppression, and hypertension) and a high relapse rate, the reported efficacy of oral cyclosporine for the treatment of AA has ranged from 25% in some trials to 76.7% in others, when combined with methylprednisolone [11].

The prognosis of the disease is unpredictable. Current data suggest 34%–50% of patients recover within 1 year, while 14%–25% of patients will progress to AT or AU, at which point patients rarely fully recover [12].

### Conclusion

In present study it has been concluded that oral cyclosporine found to be better than betamethasone minipulse therapy in treatment of cases of AA.

### References

1. Amor KT, Ryan C, Menter A. The use of cyclosporine in dermatology: part I. *J Am Acad Dermatol* 2010;63:925-946.
2. Alkhalifah A, Alsantali A, Wang E, McElwee KJ, Shapiro J. Alopecia areata update: part II. Treatment. *J Am Acad Dermatol* 2010;62:191-202.
3. Yang CC, Lee CT, Hsu CK, Lee YP, Wong TW, Chao SC, *et al.* Early intervention with high-dose steroid pulse therapy prolongs disease-free interval of severe alopecia areata: A retrospective study. *Ann Dermatol* 2013;25:471-474.
4. Kar BR, Handa S, Dogra S, Kumar B. Placebo-controlled oral pulse prednisolone therapy in alopecia areata. *J Am Acad Dermatol* 2005;52:287-290.
5. Kurosawa M, Nakagawa S, Mizuashi M, Sasaki Y, Kawamura M, Saito M, *et al.* A comparison of the efficacy, relapse rate and side effects among three

- modalities of systemic corticosteroid therapy for alopecia areata. *Dermatology* 2006;212:361-365.
6. Lester RS, Knowles SR, Shear NH. The risks of systemic corticosteroid use. *Dermatol Clin* 1998;16:277-288.
  7. Khaitan BK, Mittal R, Verma KK. Extensive alopecia areata treated with betamethasone oral mini-pulse therapy: an open uncontrolled study. *Indian J Dermatol Venereol Leprol* 2004;70:350-353.
  8. Sharma VK, Gupta S. Twice weekly 5 mg dexamethasone oral pulse in the treatment of extensive alopecia areata. *J Dermatol* 1999;26:562-565.
  9. Deshpande D, Dhurat R, Saraogi P, Mishra S, Nayak C. Extensive alopecia areata: not necessarily recalcitrant to therapy! *Int J Trichology* 2011;3:80-83
  10. Jang YH, Kim SL, Lee KC, Kim MJ, Park KH, Lee WJ, Lee SJ, Kim DW. A comparative study of oral cyclosporine and betamethasone minipulse therapy in the treatment of alopecia areata. *Annals of dermatology* 2016;28(5):569-74.
  11. Park J, Yoo KH, Rho YK, Han TY, Li K, Seo SJ, *et al.* Comparison of therapeutic effect of high dose corticosteroid pulse therapy and combination therapy of cyclosporine with low does corticosteroid for severe alopecia areata. *Korean J Dermatol* 2009;47:1220-1226.
  12. Sharma VK. Pulsed administration of corticosteroids in the treatment of alopecia areata. *Int J Dermatol* 1996;35:133- 136.